

Microcirculatory changes identified by photoacoustic microscopy in patients with complex regional pain syndrome type I after stellate ganglion blocks

Yong Zhou
Xiaobin Yi
Wenxin Xing
Song Hu
Konstantin I. Maslov
Lihong V. Wang

Microcirculatory changes identified by photoacoustic microscopy in patients with complex regional pain syndrome type I after stellate ganglion blocks

Yong Zhou,^a Xiaobin Yi,^{b,*} Wenxin Xing,^a Song Hu,^a Konstantin I. Maslov,^a and Lihong V. Wang^{a,*}

^aWashington University in St. Louis, Department of Biomedical Engineering, Optical Imaging Laboratory, One Brookings Drive, Campus Box 1097, St. Louis, Missouri 63130, United States

^bWashington University School of Medicine, Department of Anesthesiology/Pain Management, 660 South Euclid Avenue, Campus Box 8054, St. Louis, Missouri 63110, United States

Abstract. Complex regional pain syndrome (CRPS) is a chronic pain syndrome that causes intractable pain, disability, and poor quality of life for patients. The etiology and pathophysiology of CRPS are still poorly understood. Due to a lack of proper diagnostic tools, the prognosis of CRPS is primarily based on clinical observation. The objective of this work is to evaluate a new imaging modality, photoacoustic microscopy (PAM), for assisting diagnoses and monitoring the progress and treatment outcome of CRPS. Blood vasculature and oxygen saturation (sO_2) were imaged by PAM from eight adult patients with CRPS-1. Patients' hands and cuticles were imaged both before and after stellate ganglion block (SGB) for comparison. For all patients, both vascular structure and sO_2 could be assessed by PAM. In addition, more vessels and stronger signals were observed after SGB. The results show that PAM can help diagnose and monitor CRPS. © 2014 Society of Photo-Optical Instrumentation Engineers (SPIE) [DOI: [10.1117/1.JBO.19.8.086017](https://doi.org/10.1117/1.JBO.19.8.086017)]

Keywords: complex regional pain syndrome; photoacoustic microscopy; stellate ganglion block.

Paper 140358R received Jun. 5, 2014; revised manuscript received Aug. 1, 2014; accepted for publication Aug. 1, 2014; published online Aug. 21, 2014.

1 Introduction

Complex regional pain syndrome (CRPS) is a pain disorder characterized by severe and disproportionate pain, autonomic changes such as abnormal regulation of blood flow and sweating, edema of skin and subcutaneous tissues, motor disorders, and dystrophic changes. The pathophysiological mechanism of CRPS is still poorly understood, although our knowledge of this syndrome has increased significantly.^{1–3} Multiple factors, including vascular and microcirculatory dysfunction, neurogenic inflammation,⁴ and alteration in sympathetic and catecholaminergic function, as well as peripheral and central sensitization may all play important roles in the pathogenesis of this disabling syndrome.⁵ However, due to the connection between the microvascular blood supply and the development of neuropathic pain,⁶ microcirculatory parameters including rate and volume of blood flow and tissue oxygen saturation (sO_2) are of considerable interest for potentially diagnosing CRPS and monitoring its progress.

There is increasing evidence to show that inflammatory processes and immune reactions are involved in the pathophysiology of CRPS.⁷ In a systemic review and meta-analysis study, Parkitny et al.⁴ concluded that CRPS is associated with proinflammatory states in the blood, blister fluids, and cerebrospinal fluid. The CRPS-related inflammation may change the sympathetic tone of blood vessels and, therefore, affect blood supply and tissue oxygenation. The acute and chronic phases of CRPS demonstrate different inflammatory features in both clinical manifestations and inflammatory profiles. The measurement of

microcirculatory parameters, such as blood flow rate, blood volume, and blood oxygen saturation (sO_2), can be used to potentially diagnose the presence of CRPS, to indicate the activity of the disease, and to monitor the effectiveness of the therapeutic intervention.

In pain studies, traditional techniques for detecting microcirculatory parameters include functional magnetic resonance imaging (fMRI) and positron emission tomography (PET).⁸ However, both have limitations: fMRI makes indirect measurements by the blood-oxygenation-level dependent method^{9,10} or makes direct flow measurements with low sensitivity by the arterial spin labeling method;¹¹ PET has to use radioactive tracers to measure blood flow directly.¹² To overcome these limitations, optical methods provide alternative ways to make direct, sensitive, noninvasive, and nonionizing measurements of blood flow and sO_2 in pain studies.^{13–16} Optical spectroscopic methods, such as near-infrared spectroscopy¹³ and micro-lightguide spectrophotometry,¹⁴ can provide noninvasive measurement of average blood flow and sO_2 , but with poor spatial resolution. Optical coherence tomography and optical Doppler imaging^{15,16} provide blood vasculature anatomy imaging with high spatial resolution and sensitive measurements of flow speed, but lack high sensitivity for measuring sO_2 because their imaging contrasts are based on optical scattering.

Recently, photoacoustic microscopy (PAM) has emerged as a powerful modality for biomedical imaging.^{17–19} In PAM, tissue is irradiated by a short-pulsed laser beam. Some of the light is absorbed and partially converted to heat, which subsequently induces acoustic waves [termed photoacoustic (PA) waves] via thermoelastic expansion. Because hemoglobin has strong

*Address all correspondence to: Xiaobin Yi and Lihong V. Wang, E-mail: yix@anest.wustl.edu and lhwang@seas.wustl.edu

absorption in the visible spectral region, PAM has high sensitivity in blood vasculature anatomy imaging²⁰ and flow imaging.^{21,22} In addition, because oxygenated hemoglobin (HbO₂) and deoxygenated hemoglobin (Hb) have different absorption spectra, PAM can also accurately measure sO₂. Thus, all the aforementioned microcirculatory parameters, including blood flow rate, blood volume, and blood oxygen saturation (sO₂), can be measured by PAM. So far, functional PAM has been successfully demonstrated in both animals^{23–25} and humans.²⁶

The diagnosis of CRPS is based on clinical manifestations and there are limited laboratory tests or image studies to verify the diagnosis. With its high spatial resolution and label-free nature, PAM is potentially an ideal tool for monitoring and diagnosing CRPS by imaging peripheral blood perfusion. In this work, we performed a series of experiments to show the feasibility of this new imaging tool.

2 Methods

2.1 Subjects

In this prospective observational study, we screened patients with a possible diagnosis of CRPS-I, who were referred to the Pain Management Center of Washington University in St. Louis between January 2011 and December 2011. Nine adult patients (28 to 69 years old, six female, three male) with CRPS-I were recruited. Patients with pain in only one upper extremity were selected to participate in the study. One patient withdrew from the study. Patients were considered to be candidates for the study if they were diagnosed with CRPS-I by using the proposed new diagnostic criteria of the International Association for the Study of Pain.²⁷ All patients signed consents to be involved in the study. All human research procedures were carried out in conformity with the protocol approved by the Institutional Review Board at Washington University in St. Louis.

For all the patients, symptoms and signs of CRPS were present for less than one year. Average pain level was 5 or higher on a numerical rating score scale of 0 to 10 (with 0 being no pain and 10 being the worst imaginable pain). Exclusion criteria were pregnancy, coagulopathy, fever, general infection or local infection at the block puncture site, substance abuse, peripheral neuropathy, or any other diseases that may account for signs and symptoms mimicking CRPS.

2.2 Procedures

Benefits and risks of stellate ganglion block (SGB) were explained to the patients in detail. A written consent was obtained for the procedure. ASA standard monitors were applied during the procedure and postprocedure in the recovery room. The skin temperature of the hands was measured before and 10 min after the procedure. SGB on the cervical sympathetic chain was performed at the C7 vertebral level using the standard anterior paratracheal approach under fluoroscopic guidance. The patient was placed in the supine position with the head slightly hyperextended. The needle entry point was fluoroscopically identified by anterior-posterior view at the junction of the C7 vertebral body and transverse process on the side of the diseased limb. Sterile techniques were used throughout the entire procedure. After sterilization and preparation, 1 to 3 ml of 1% lidocaine was used for skin infiltration at the needle entry point. Then a 10-mm, 25-gauge nerve block needle was inserted and

advanced to the junction of the transverse process and the corresponding C7 vertebral body. Bony contact was made. The appropriate needle positioning was confirmed by anterior-posterior and lateral views. Once the needle was confirmed in the correct position fluoroscopically, aspiration was made for negative blood and other body fluids. Then a small amount (0.5 to 1 ml) of contrast dye was injected to visualize and prevent potential intravascular injection. After an adequate craniocaudal contrast dye spread from C5 to T1 was obtained, an injection of 10 ml of 0.25% bupivacaine with 1:200,000 epinephrine was given in 2-ml increments, with interval negative aspiration. The patient was observed in the recovery area for 15 min after the procedure. Skin temperature in the block side increased $1.1 \pm 0.1^\circ\text{C}$ 10 min after SGB. Meanwhile, the pain level reduced by 2.5 ± 0.6 on discharge.

The experimental paradigm consisted of two imaging sessions with an SGB between the sessions. For each patient, the back of their hand and the cuticle of the same hand were imaged before SGB (baseline) and then after SGB. Two sites [Fig. 1(B)] were chosen to image: superficial microvasculature at the cuticle and deeper and larger vessels at the back of the hand.

2.3 Photoacoustic Microscopy

According to its light illumination mechanism, PAM can be classified into two categories: acoustic-resolution (AR-) PAM and optical-resolution (OR-) PAM. In AR-PAM, the light is weakly focused and the lateral resolution is determined by the acoustic focusing of the ultrasonic transducer. In OR-PAM, the light is tightly focused, thus the lateral resolution is determined by the optical focusing provided by the objective. The axial resolution of both AR- and OR-PAM is determined by the bandwidth of the transducer used in the system. Usually optical focusing is much tighter than acoustic focusing, therefore, OR-PAM has a better lateral resolution than AR-PAM. However, since acoustic scattering is much weaker than optical scattering in soft tissue, AR-PAM can focus deeper than OR-PAM. To monitor hemodynamic changes with both high spatial resolution and deep penetration, both AR- and OR-PAM systems were used in this research. The schematics are shown in Fig. 1(A). In the AR-PAM system, a donut-shaped illumination is formed when light passes through the conical lens. A 20-MHz ultrasonic transducer collects the PA signals. In the OR-PAM system, light illumination and acoustic collection are achieved by an ultrasound-optical beam combiner. A 50-MHz ultrasonic transducer detects the PA signals. Each laser pulse generates a one-dimensional depth-resolved image (A-line) in both the AR- and OR-PAM systems. By two-dimensional (2-D) raster-scanning of the entire area, a three-dimensional (3-D) image can be acquired. For more accurate sO₂ calculation in both AR- and OR-PAM systems, a photodiode compensates for the local fluence fluctuation. A detailed system description can be found in our previous papers.^{28–30} The lateral resolutions of the AR- and OR-PAM systems are 80 and 3 μm , respectively. To measure sO₂, light at two wavelengths, 570 and 578 nm, was used in both AR- and OR-PAM. The PA signal from both wavelengths can be described as

$$P(\lambda_1) = k \times [\epsilon_{\text{Hb}}(\lambda_1)C_{\text{Hb}} + \epsilon_{\text{HbO}_2}(\lambda_1)C_{\text{HbO}_2}], \quad (1)$$

$$P(\lambda_2) = k \times [\epsilon_{\text{Hb}}(\lambda_2)C_{\text{Hb}} + \epsilon_{\text{HbO}_2}(\lambda_2)C_{\text{HbO}_2}], \quad (2)$$

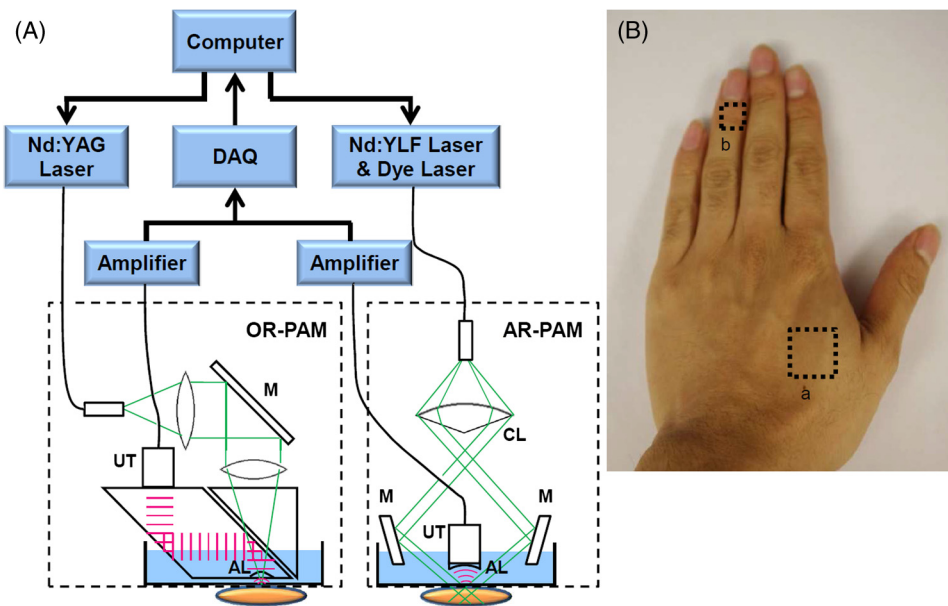

Fig. 1 (A) Schematic of the optical-resolution (OR-PAM) and acoustic-resolution photoacoustic microscopy (AR-PAM) systems. AL, acoustic lens; CL, conical lens; DAQ, data acquisition system; M, mirror; UT, ultrasound transducer. (B) Photograph of the hand, showing the scanned regions: (a) region scanned by AR-PAM and (b) region scanned by OR-PAM.

where P denotes PA signal amplitude, λ_1 and λ_2 denote the first and second wavelengths, k denotes a system-dependent constant, ε denotes the molar extinction coefficient, Hb denotes deoxygenated hemoglobin, HbO_2 denotes the oxygenated hemoglobin, and C denotes the molar concentration. Based on Eqs. (1) and (2), we can solve for C_{Hb} and C_{HbO_2} . In the end, sO_2 can be calculated as

$$\text{sO}_2 = \frac{C_{\text{HbO}_2}}{C_{\text{HbO}_2} + C_{\text{Hb}}} \quad (3)$$

3 Results

Typical AR- and OR-PAM hand images of patients are shown in Figs. 2 and 3, respectively. For fair comparisons, the distance

Fig. 2 Maximum amplitude projection (MAP) images of vasculature in the back of one patient's hand by AR-PAM. MAP image in the depth range between 0.4 and 0.7 mm before block (a) and after block (b). MAP image in the depth range between 0.7 and 1 mm before block (c) and after block (d). NPA, normalized photoacoustic amplitude.

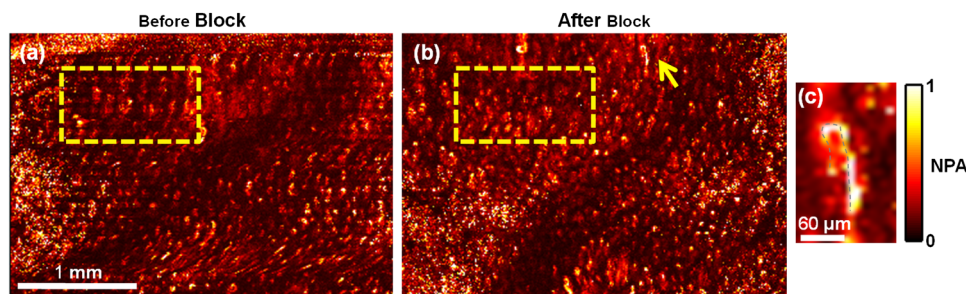

Fig. 3 OR-PAM vasculature image of the fingertip of one patient. MAP of scanned region before block (a) and after block (b). The dashed box represents the region used for statistical analysis. (c) Close-up image of the capillary loop indicated by the arrow in (b).

between the patient's hand and the ultrasonic transducer was adjusted to be the same before and after SGB for imaging. In AR-PAM, a ~ 6 mm by 6 mm field of view was scanned. Signals down to 1 mm deep were collected. Due to the high axial resolution of AR-PAM, we were able to differentiate signals from different depths. Maximum-amplitude-projection images along the depth direction, with ranges of 0.4 to 0.7 mm and 0.7 to 1.0 mm, are shown in Fig. 2. Two major differences can be easily seen: more blood vessels and stronger signals after the block. Because the local optical fluence fluctuation had been compensated for, the PA signal was mainly dependent on the absorption coefficient of the target. Thus, an increase in the PA signal indicates an increase in the local absorption coefficient, probably due to increased blood concentration or volume. Therefore, we suspect that there was increasing blood perfusion and blood vessel dilation after the block.

Typical blood vessels in the finger cuticle imaged by OR-PAM are shown in Fig. 3. As indicated in Figs. 3(b) and

3(c), OR-PAM successfully imaged a single capillary loop, which is the smallest vessel in human blood circulation.³¹ As shown in Fig. 3(b), a stronger signal was found after the block which is consistent with the results from AR-PAM.

Statistical analysis of all the patient data are shown in Fig. 4. Figure 4(a) shows the average increase in signal intensity at different depths after the block. On average, there was $>50\%$ signal increase in all depth ranges. In addition, the signal increased most within the 0.1- to 0.4-mm depth range, where the capillary bed is located. Similar results from OR-PAM can be found in Fig. 4(c). According to the dual-wavelength measurement by AR-PAM, the average sO_2 increased $\sim 4\%$.

4 Discussion

CRPS-1 is a difficult clinical condition to diagnose and treat. Early diagnosis and management are necessary to prevent a long-standing or permanent disability. The diagnosis of CRPS-1 is primarily based on clinical observation and assessment of

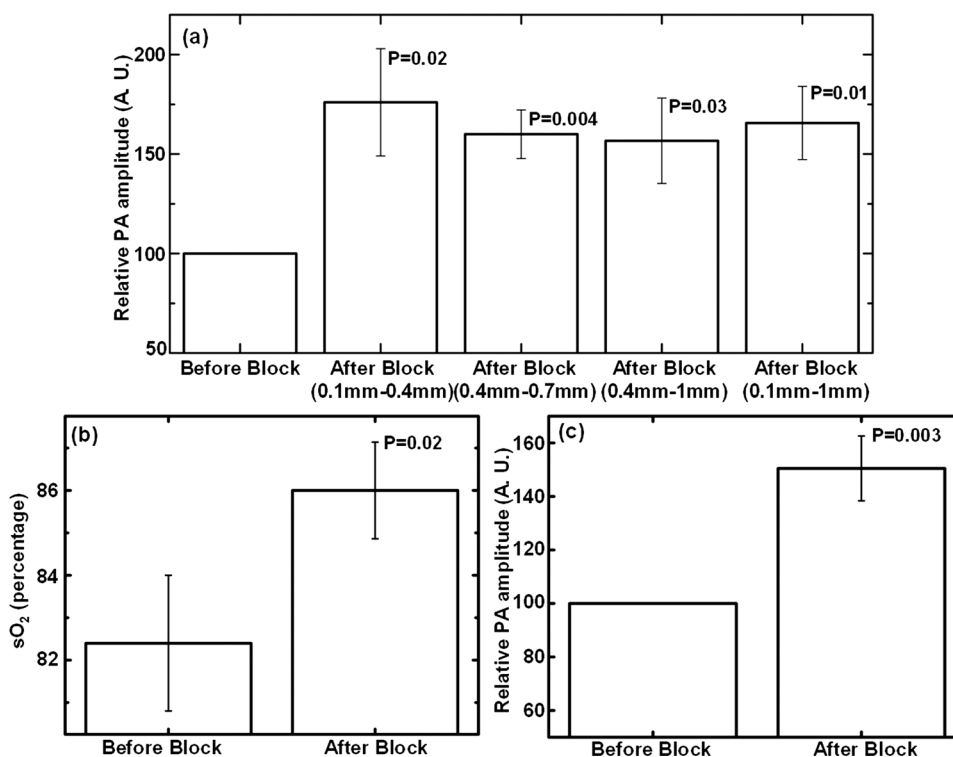

Fig. 4 (a) Normalized photoacoustic (PA) signal measured by AR-PAM before and after block in different depth ranges. (b) Average sO_2 measured by AR-PAM before and after block. (c) Normalized PA signal measured by OR-PAM before and after block.

symptoms and signs, although a diagnostic algorithm has recently been proposed.³² A unique pathophysiological mechanism for CRPS-1 has not yet been established, therefore, sensitive and specific laboratory diagnostic parameters are lacking, resulting in difficulties in making valid diagnosis and distinguishing CRPS from other extremity pain entities. Several diagnostic procedures, such as bone scintigraphy, plain radiographs, quantitative sensory testing, skin temperature measurements, and fMRI are used to support the diagnosis of CRPS. However, they require pathognomonic markers. For example, the recommended three-phase bone scan demonstrated both cortical and cancellous osteopenia in CRPS patients and controls treated with casting.³³ Meanwhile, there are no universally accepted tools to measure the effectiveness of treatment. It is known that CRPS is accompanied by impaired microcirculation of the affected tissue,^{34–36} such as vasoconstriction and reduced regional blood flow³⁷ and oxygenation,¹⁴ which then leads to skin temperature change,^{34,38} pain, and atrophic changes. Thus, a direct noninvasive measurement of microcirculation is of considerable interest for accurate and early diagnosis of CRPS. PAM is shown to be a powerful tool for studying the microcirculatory system at the site of CRPS. In the presented results, the blood perfusion increase after SGB was directly observed, which is consistent with the patients' subjective sense of pain relief. Based on time-of-flight in the depth direction and raster 2-D scanning in the horizontal direction, PAM can reconstruct 3-D information of the blood vessel anatomy and the distributions of hemoglobin concentration and oxygen saturation, which may provide additional information for diagnosis and improvement after treatment. Our experiments show that a relatively obvious blood perfusion increase after SGB exists at the shallow depth where the capillary bed is located. Although the data are preliminary, they suggest a strong relation between the development of CRPS and microcirculatory changes.

PAM is able to measure the oxygen saturation in a single blood vessel²⁹ or the average values in a desired area. Pain, autonomic changes, and functioning impairment in patients with CRPS may be related more to the actual tissue extraction of oxygen and nutrients in the affected area than to the supply of oxygen and nutrients from microcirculation. Some reports suggest that arterial oxygen saturation alone may not be helpful enough to diagnose CRPS,^{39,40} thus venous oxygen saturation is essential.⁴⁰ Due to its absorption contrast mechanism, PAM with double wavelengths is sensitive to both oxyhemoglobin and deoxyhemoglobin, and is able to measure the oxygen saturation in both arteries and veins.

SGB with local anesthetics is used frequently in the management of CRPS-1 of the upper extremities, with variable degrees of success in pain relief and improvement of function.⁵ This inconsistency of outcome may be related to sympathetically maintained pain (SMP) and sympathetically independent pain (SIP).⁴¹ SMP may be differentiated from SIP by a sympatholytic challenge provided by an intravenous injection of the α -adrenergic blocker phentolamine or sympathetic blocks.^{42,43} Our preliminary data indicated only a subset of patients responded to SGB well, with significant pain relief and changes of PA signal and sO_2 , which supports the observation that "neuropathic pain is mediated or maintained by the sympathetic nervous system in only a subset of patients."⁴³

Despite the advantages listed above, the 2-D scanning of current PAM has a relatively long acquisition time, which leads to

some motion artifacts in the image. Further improvement of imaging speed is possible by implementing mirror scanning.⁴⁴ Limited by the strong attenuation of high-frequency acoustic signals, the AR-PAM system used in this work can image only as deep as 3 mm in biological tissue. To investigate the microcirculatory changes of deep tissue, such as muscles and bones in the area affected by CRPS, an AR-PAM system with a lower central frequency transducer (e.g., 5 MHz) can be used in the future, which would extend the imaging depth to 4 cm.²⁵ Based on a small number of subjects, our data are promising but preliminary. Randomized, controlled, and double-blinded clinical trials are needed to verify the clinical application of PAM systems to CRPS evaluation and management.

5 Conclusion

In this paper, peripheral blood vessels in two sites in patients' hands were imaged by PAM systems. From pre- to post-SGB block, there were a 50% increase in signal intensity of PAM and 4% increase in sO_2 , which agreed with the increased temperature and decreased pain level.^{6,7} The results showed that blood perfusion increased after SGB, which is consistent with prior reports. Unlike other imaging methods, PAM can provide noninvasive high spatial resolution images as well as functional sO_2 measurement. In these preliminary results, PAM showed its potential in helping both monitoring and diagnosing CRPS.

Acknowledgments

This work was sponsored in part by National Institutes of Health grants DP1 EB016986 (NIH Director's Pioneer Award), R01 CA186567 (NIH Director's Transformative Research Award), and R01 CA159959. L.V. W. has a financial interest in Microphotoacoustics, Inc. and Endra, Inc., which, however, did not support this work; K.I. M. has a financial interest in Microphotoacoustics, Inc.

References

1. S. Bruehl, "An update on the pathophysiology of complex regional pain syndrome," *Anesthesiology* **113**(3), 713–725 (2010).
2. T. Lubenow and M. Jaycox, "Current trends in the diagnosis and treatment of complex regional pain syndrome," *ASA Refresh. Courses Anesthesiol.* **40**(1), 95–104 (2012).
3. R. J. Schwartzman, G. M. Alexander, and J. Grothusen, "Pathophysiology of complex regional pain syndrome," *Expert Rev. Neurother.* **6**(5), 669–681 (2006).
4. L. Parkitny et al., "Inflammation in complex regional pain syndrome A systematic review and meta-analysis," *Neurology* **80**(1), 106–117 (2013).
5. F. van Eijs et al., "Predictors of pain relieving response to sympathetic blockade in complex regional pain syndrome type 1," *Anesthesiology* **116**(1), 113–121 (2012).
6. M. Schurmann et al., "Assessment of the peripheral microcirculation using computer-assisted venous congestion plethysmography in post-traumatic complex regional pain syndrome type I," *J. Vasc. Res.* **38**(5), 453–461 (2001).
7. M. Dirckx et al., "Effect of immunomodulating medications in complex regional pain syndrome A systematic review," *Clin. J. Pain* **28**(4), 355–363 (2012).
8. X. Moisset and D. Bouhassira, "Brain imaging of neuropathic pain," *Neuroimage* **37**(S1), S80–S88 (2007).
9. D. Owen et al., "Quantification of pain-induced changes in cerebral blood flow by perfusion MRI," *Pain* **136**(1), 85–96 (2008).
10. A. Lebel et al., "fMRI reveals distinct CNS processing during symptomatic and recovered complex regional pain syndrome in children," *Brain* **131**(7), 1854–1879 (2008).

11. J. A. Detre et al., "Perfusion imaging," *Magn. Reson. Med.* **23**(1), 37–45 (1992).
12. R. C. Coghill et al., "Global cerebral blood flow decreases during pain," *J. Cereb. Blood Flow Metab.* **18**(2), 141–147 (1998).
13. T. Okano et al., "Use of near-infrared spectroscopy to evaluate stellate ganglion block," *Reg. Anesth Pain Med.* **26**(2), 186 (2001).
14. M. Koban et al., "Tissue hypoxia in complex regional pain syndrome," *Pain* **104**(1–2), 149–157 (2003).
15. Y. Zhao et al., "Phase-resolved optical coherence tomography and optical Doppler tomography for imaging blood flow in human skin with fast scanning speed and high velocity sensitivity," *Opt. Lett.* **25**(2), 114–116 (2000).
16. W. E. Ackerman, M. A. Munir, and J.-M. Zhang, "Assessment of laser Doppler imaging for the diagnosis of complex regional pain syndrome I," *J. Neuropathic Pain Symptom Palliation* **1**(4), 13–20 (2005).
17. X. Wang et al., "Noninvasive laser-induced photoacoustic tomography for structural and functional in vivo imaging of the brain," *Nat. Biotechnol.* **21**(7), 803–806 (2003).
18. H. F. Zhang et al., "Functional photoacoustic microscopy for high-resolution and noninvasive in vivo imaging," *Nat. Biotechnol.* **24**(7), 848–851 (2006).
19. Y. Zhou et al., "Photoacoustic microscopy of bilirubin in tissue phantoms," *J. Biomed. Opt.* **17**(12), 126019 (2012).
20. C. Zhang et al., "Slow-sound photoacoustic microscopy," *Appl. Phys. Lett.* **102**(16), 163702 (2013).
21. J. Y. Liang et al., "Cross-correlation-based transverse flow measurements using optical resolution photoacoustic microscopy with a digital micromirror device," *J. Biomed. Opt.* **18**(9), 096004 (2013).
22. Y. Zhou et al., "Calibration-free in vivo transverse blood flowmetry based on cross correlation of slow time profiles from photoacoustic microscopy," *Opt. Lett.* **38**(19), 3882–3885 (2013).
23. L. D. Liao et al., "Transcranial imaging of functional cerebral hemodynamic changes in single blood vessels using in vivo photoacoustic microscopy," *J. Cereb. Blood Flow Metab.* **32**(6), 938–951 (2012).
24. J. Y. Liang et al., "Random-access optical-resolution photoacoustic microscopy using a digital micromirror device," *Opt. Lett.* **38**(15), 2683–2686 (2013).
25. L. H. V. Wang and S. Hu, "Photoacoustic tomography: in vivo imaging from organelles to organs," *Science* **335**(6075), 1458–1462 (2012).
26. C. P. Favazza, L. A. Cornelius, and L. V. Wang, "In vivo functional photoacoustic microscopy of cutaneous microvasculature in human skin," *J. Biomed. Opt.* **16**(2), 026004 (2011).
27. R. N. Harden et al., "Validation of proposed diagnostic criteria (the 'Budapest Criteria') for complex regional pain syndrome," *Pain* **150**(2), 268–274 (2010).
28. K. Maslov, G. Stoica, and L. V. Wang, "In vivo dark-field reflection-mode photoacoustic microscopy," *Opt. Lett.* **30**(6), 625–627 (2005).
29. S. Hu, K. Maslov, and L. V. Wang, "Second-generation optical-resolution photoacoustic microscopy with improved sensitivity and speed," *Opt. Lett.* **36**(7), 1134–1136 (2011).
30. Y. Zhou, J. J. Yao, and L. H. V. Wang, "Optical clearing-aided photoacoustic microscopy with enhanced resolution and imaging depth," *Opt. Lett.* **38**(14), 2592–2595 (2013).
31. I. M. Braverman, "The cutaneous microcirculation," *J. Investig. Dermatol. Symp. Proc.* **5**(1), 3–9 (2000).
32. R. S. G. M. Perez et al., "Diagnostic criteria for CRPS I: differences between patient profiles using three different diagnostic sets," *Eur. J. Pain* **11**(8), 895–902 (2007).
33. D. R. Bickerstaff and J. A. Kanis, "Algodystrophy: an under-recognized complication of minor trauma," *Br. J. Rheumatol.* **33**(3), 240–248 (1994).
34. G. Wasner et al., "Vascular abnormalities in reflex sympathetic dystrophy (CRPS I): mechanisms and diagnostic value," *Brain* **124**(3), 587–599 (2001).
35. R. Baron et al., "Relation between sympathetic vasoconstrictor activity and pain and hyperalgesia in complex regional pain syndromes: a case-control study," *Lancet* **359**(9318), 1655–1660 (2002).
36. P. J. Albrecht et al., "Pathologic alterations of cutaneous innervation and vasculature in affected limbs from patients with complex regional pain syndrome," *Pain* **120**(3), 244–266 (2006).
37. H. Kurvers et al., "Reflex sympathetic dystrophy: evolution of microcirculatory disturbances in time," *Pain* **60**(3), 333–340 (1995).
38. F. Birklein et al., "Experimental tissue acidosis leads to increased pain in complex regional pain syndrome (CRPS)," *Pain* **87**(2), 227 (2000).
39. E. C. Tan, M. H. de Keijzer, and R. J. A. Goris, "Capillary blood gas analysis in complex regional pain syndrome: a pilot study," *Ann. Clin. Biochem.* **40**(5), 569–571 (2003).
40. E. C. Tan et al., "Impaired oxygen utilization in skeletal muscle of CRPS I patients," *J. Surg. Res.* **173**(1), 145–152 (2012).
41. R. Melzack et al., "Trigeminal neuralgia and atypical facial pain: use of the McGill pain questionnaire for discrimination and diagnosis," *Pain* **27**(3), 297–302 (1986).
42. S. N. Raja et al., "Systemic alpha-adrenergic blockade with phentolamine: a diagnostic test for sympathetically maintained pain," *Anesthesiology* **74**(4), 691–698 (1991).
43. S. N. Raja and R.-D. Treede, "Testing the link between sympathetic efferent and sensory afferent fibers in neuropathic pain," *Anesthesiology* **117**(1), 173–177 (2012).
44. J. Yao et al., "Wide-field fast-scanning photoacoustic microscopy based on a water-immersible MEMS scanning mirror," *J. Biomed. Opt.* **17**(8), 080505 (2012).

Biographies of the authors are not available.